Figure 1.  
the electrode leads



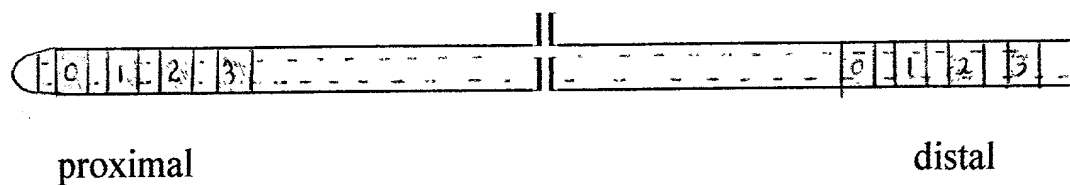

O.D. ~ 2 mm.

Figure 2.  
neurovascular supply of the phallus  
corpus cavernosum

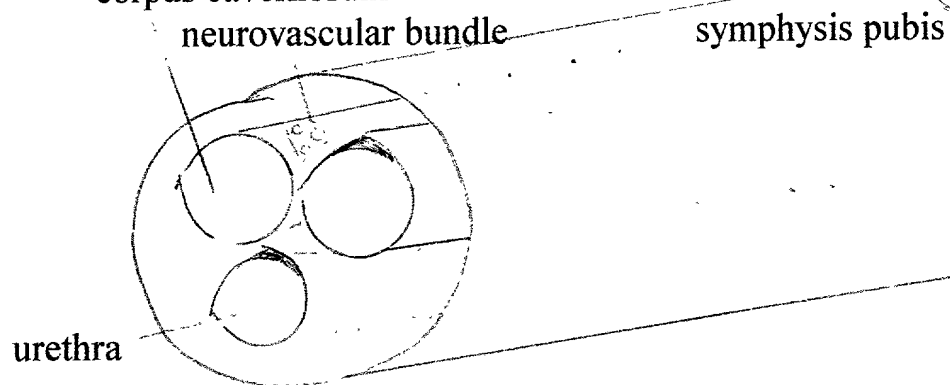

Figure 3.



circumferential, transcutaneous

Figure 4.

inventive device in surgical position

